Request form / Referral



Patient Details	Date: Name: Address:	DOB:	Medicare No: Phone:	For all appointments Ph: 4965 6200 Fax: 4942 7506 Email: mackay@qldxray.com.au	J
Diag	gnostic Request. Reason for	referral and clinical hi	story.		

MRI Person OVER 16									
Head - 63551**	Head - 63507**	Hip following prior radiology - 63516							
Unexplained seizure	☐ Unexplained seizure	? septic arthritis ? Perthes disease							
☐ Unexplained chronic headache	Unexplained headache with pathologyParanasal sinus pathology unresponsive to therapy	? slipped capital femoral epiphysis							
Spine - 63554** ☐ ? cervical radiculopathy	Spine following prior radiology - 63510**	Elbow following prior radiology - 63519							
' '	?significant trauma	indetale of available							
Spine - 63557** □ ? cervical spine trauma	Wrist following prior radiology - 63522 ☐ ?scaphoid fracture								
Knee inability to extend after acute trauma - 6	Knee - 63513**								
] ? ACL tear ☐ ? Meniscal tear	☐ ?internal derangement								
mage Guided Injections - please tick option	ns below. The Radiologist will determine the best modality to	use based on the clinical indication.							
acets, side 🗆 Left 🗀 Right									
Levels	☐ Common extensor origin ☐ Elbow joint	☐ Joint ☐ Other							
Nerve roots, side	☐ Olecranon bursa ☐ Other	Hip, side □ Left □ Right							
Levels	·								
pidural steroid injection	☐ Carpal tunnel ☐ Scapholunate joint	Other							
Level	☐ APL/EPB (De Quervain's) ☐ Other	Ankle/foot, side □ Left □ Right							
20,0	Shoulder, side	Talocrural joint Subtalar joint							
	☐ Bursa ☐ Glenohumeral joint	☐ Morton's neuroma ☐ Plantar fascia							
	☐ Acromioclavicular joint	□ Achilles							
Myocardial Perfusion Studies (Nuclear Med 51329	licine) - 24 mths+ since prior MPS, age 17+ c ischaemia; and one of the following applies: due to a) body habitus, including obesity, b) arrhythmia, including atrial juired for a stress echo to provide adequate information	fibrillation							
Myocardial Perfusion Studies (Nuclear Media 1329	licine) - 24 mths+ since prior MPS, age 17+ c ischaemia; and one of the following applies: due to a) body habitus, including obesity, b) arrhythmia, including atrial juired for a stress echo to provide adequate information	fibrillation Queensland X-Ray Internal Use Only							
Myocardial Perfusion Studies (Nuclear Med 61329	licine) - 24 mths+ since prior MPS, age 17+ c ischaemia; and one of the following applies: due to a) body habitus, including obesity, b) arrhythmia, including atrial juired for a stress echo to provide adequate information	Queensland X-Ray Internal Use Only							
Myocardial Perfusion Studies (Nuclear Media 1329	licine) - 24 mths+ since prior MPS, age 17+ c ischaemia; and one of the following applies: due to a) body habitus, including obesity, b) arrhythmia, including atrial juired for a stress echo to provide adequate information	Queensland X-Ray Internal Use Only Medical Imaging Final Check Yes No							
Myocardial Perfusion Studies (Nuclear Media 1329	licine) - 24 mths+ since prior MPS, age 17+ c ischaemia; and one of the following applies: due to a) body habitus, including obesity, b) arrhythmia, including atrial juired for a stress echo to provide adequate information	Queensland X-Ray Internal Use Only Medical Imaging Final Check Yes No							
Myocardial Perfusion Studies (Nuclear Media 1329	licine) - 24 mths+ since prior MPS, age 17+ c ischaemia; and one of the following applies: due to a) body habitus, including obesity, b) arrhythmia, including atrial juired for a stress echo to provide adequate information	Queensland X-Ray Internal Use Only Medical Imaging Final Check Pregnant Front Office Check Patient Identification verified							
Myocardial Perfusion Studies (Nuclear Media 1329	licine) - 24 mths+ since prior MPS, age 17+ c ischaemia; and one of the following applies: due to a) body habitus, including obesity, b) arrhythmia, including atrial juired for a stress echo to provide adequate information	Queensland X-Ray Internal Use Only Medical Imaging Final Check Pregnant Front Office Check Patient Identification verified Procedure and consent verified							
Myocardial Perfusion Studies (Nuclear Med 51329	licine) - 24 mths+ since prior MPS, age 17+ c ischaemia; and one of the following applies: due to a) body habitus, including obesity, b) arrhythmia, including atrial juired for a stress echo to provide adequate information	Queensland X-Ray Internal Use Only Medical Imaging Final Check Pregnant Front Office Check Patient Identification verified Procedure and consent verified Correct side and site verified							
Myocardial Perfusion Studies (Nuclear Med 51329	licine) - 24 mths+ since prior MPS, age 17+ c ischaemia; and one of the following applies: due to a) body habitus, including obesity, b) arrhythmia, including atrial juired for a stress echo to provide adequate information	Queensland X-Ray Internal Use Only Medical Imaging Final Check Pregnant Front Office Check Patient Identification verified Procedure and consent verified Correct side and site verified Correct patient data and side markers							
Myocardial Perfusion Studies (Nuclear Med 61329	licine) - 24 mths+ since prior MPS, age 17+ c ischaemia; and one of the following applies: due to a) body habitus, including obesity, b) arrhythmia, including atrial juired for a stress echo to provide adequate information	Queensland X-Ray Internal Use Only Medical Imaging Final Check Pregnant Front Office Check Patient Identification verified Procedure and consent verified Correct side and site verified Correct patient data and side markers Tech initials:							
Myocardial Perfusion Studies (Nuclear Med 61329	licine) - 24 mths+ since prior MPS, age 17+ c ischaemia; and one of the following applies: due to a) body habitus, including obesity, b) arrhythmia, including atrial juired for a stress echo to provide adequate information	Queensland X-Ray Internal Use Only Medical Imaging Final Check Pregnant Front Office Check Patient Identification verified Procedure and consent verified Correct side and site verified Correct patient data and side markers							
Unable to exercise to the extent rec Failed previous stress echo (in last 2: Practitioner's Name: Address:	licine) - 24 mths+ since prior MPS, age 17+ c ischaemia; and one of the following applies: due to a) body habitus, including obesity, b) arrhythmia, including atrial guired for a stress echo to provide adequate information 4 months)	Queensland X-Ray Internal Use Only Medical Imaging Final Check Pregnant Front Office Check Patient Identification verified Procedure and consent verified Correct side and site verified Correct patient data and side markers Tech initials:							



BMD - subject to Medicare criteria (Please tick box below)

12321 12 mths+ since prior BMD. 12 mths since significant change in therapy

12320 First BMD, age 70+ **12312** 12 mths+ since prior BMD

(please also tick description)

12306 24 mths+ since prior BMD (please also tick description)

12315 24 mths+ since prior BMD

(please also tick description)

5 years since prior BMD, age 70 years+ with no to mild osteopenia (T-score 0 to -1.5) on prior BMD

☐ Male hypogonadism ☐ Female hypogonadism > 6mths before age 45 ☐ Prolonged glucorticoid therapy (as per MBS)

☐ Conditions associated with excess glucocorticoid secretion

☐ Scans 2 years+ with Z score -1.50 or lower, or a T score -2.50 or lower

☐ Proven malabsorptive disorders (Crohns, Coeliac)

☐ Rheumatoid arthritis ☐ Chronic liver / renal disease

12322 24 mths+ since prior BMD. Age 70+ and has moderate to marked osteopenia (T-score -1.5 to -2.5) on prior scan.

☐ Primary hyperparathyroidism

☐ 1 or more fractures after minimal trauma

☐ Monitoring osteoporosis proven by prior BMD

Conditions associated with thyroxine excess

HOSPITAL PRACTICE		CONE BEAM	PLAIN X-RAY	EOS IMAGING	OPG	FLUOROSCOPY	CT SCAN	ULTRASOUND	DUPLEX ULTRASOUND	NUCHAL TRANSLUCENCY	MAMMOGRAPHY	NUCLEAR MEDICINE	BONE DENSITOMETRY	MRI
MATER PRIVATE HOSPITAL 76 Willetts Road, North Mackay			•		•	•	•	•	•	•	3D*	•		•
COMMUNITY PRACTICES	Ph: 4965 6200 —													
FOURWAYS 96 Nebo Road, West Mackay	Fax: 4942 7506	•	•	•	•		•	•					•	•
NORTHERN BEACHES 1 Carl Street, Rural View			•				•	•						

FOURWAYS

MATER PRIVATE HOSPITAL **Queensland X-Ray** Mater Private Hospital 76 Willetts Road, Pioneer River North Mackay 4740





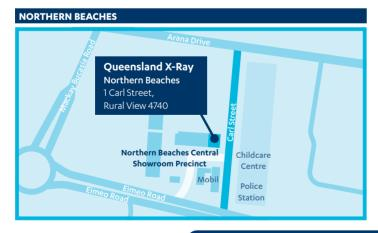

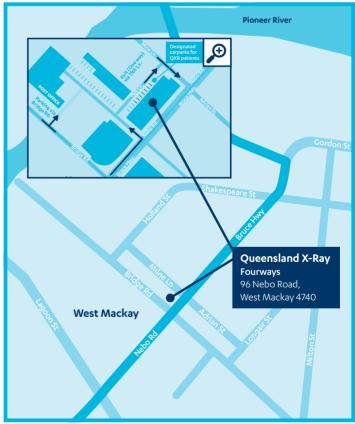

Access your images and results online. For more information, please visit qldxray.com.au/patients/online-access-patient-portal DOWNLOAD THE QXR PATIENT APP App Store Google Play

Queensland X-Ray stores your images for FIVE years. Visit us for all your medical imaging and create a complete and highly secure five-year electronic radiology record which your doctor can access 24/7.

* Contrast Enhanced Mammography

Queensland X-Ray Pty Ltd and Queensland X-Ray Hospital Partnership No 23 trading as Queensland X-Ray (a registered business name of Queensland X-Ray Pty Ltd ABN 40 094 502 208). 7022B 06/25







